# **CASE REPORT**

**Open Access** 



# Laparoscopic partial splenectomy for giant cyst using a radiofrequency-assisted device: a case report

R. Quesada<sup>1\*</sup>, I. Poves<sup>2</sup>, M. Iglesias<sup>3</sup>, E. Berjano<sup>4</sup>, L. Grande<sup>2</sup> and F. Burdío<sup>2</sup>

# Abstract

**Background:** Although radiofrequency-assisted devices have sometimes been used in partial splenectomy, this is not a common technique. This report describes the first case of laparoscopic partial splenectomy using an RF-assisted device (Coolinside) which allows both coagulation and transection of the parenchyma and eventually the protective coagulation of the remnant side.

**Case presentation:** A 27-year-old woman was found to have a giant hydatic cyst measuring  $12.0 \times 14.0 \times 16.6$  cm that mainly occupied the lower pole of the spleen and retroperitoneal space. The patient underwent a laparoscopic partial splenectomy using an RF-based device designed to accomplish both the coagulation and dissection of the splenic tissue. The estimated blood loss was less than 200 mL.

**Conclusions:** Even though RF ablation has traditionally been used for hepatic parenchymal transection, it seems equally suited to partial splenectomy. This device seems to provide good results, minimizing blood loss during partial splenectomy; however, randomized trials will be necessary to see if the results are superior to those of other techniques.

**Keywords:** Giant splenic cyst, Laparoscopic splenectomy, Radiofrequency

# Background

Partial splenectomy is increasingly being advocated as the standard of care for symptomatic splenic cysts [1]. Unfortunately, as achieving adequate hemostasis during partial splenectomy is still a great challenge, the use of the technique is currently limited. In the past, our group developed a pencil-type sealer-dissector electrosurgical device intended to minimize blood loss during surgical resection [2], based on an internally cooled radiofrequency (RF) electrode with a built-in blade for easy dissection of the coagulated tissue to avoid using an additional device. This feature has been shown to be valuable in laparoscopic surgery. We have now gained broad experience in using this device in laparoscopic hepatic surgery, which has encouraged us to expand its use towards other organs. The device is currently commercialized as the Coolinside Device (Apeiron Medical,

\* Correspondence: rita.quesada@upf.edu

<sup>1</sup>Department of Experimental and Health Sciences, Universitat Pompeu Fabra, Parc de Recerca Biomèdica de Barcelona Doctor Aiguader 88, Barcelona 08003. Spain Valencia, Spain). In the present case study, this device was utilized to reduce blood loss in a partial laparoscopic splenectomy for a symptomatic traumatic cyst.

#### **Case presentation**

A 27-year-old woman suffering from mild epigastralgia and constipation was admitted to the hospital. On clinical examination, an enlarged tender abdominal mass was palpable in the left upper quadrant 6-cm below the costal margin. Thrombocytopenia and leucopenia were also detected. Abdominal ultrasound and CT scan revealed a 19 cm splenomegaly nearby completely occupied by a giant cyst measuring  $12.0 \times 14.0 \times 16.6$  cm (approximate volume 1400 cm<sup>3</sup>) and another smaller 1.5 cm cyst. These cysts occupied the greater part of the lower pole and retroperitoneal space (see Fig. 1a). The white blood cell (WBC) count was  $3.1 \times 10^3$  cells/µL, hemoglobin was 127 g/L, MCV was 80 fL and platelet count was  $109 \times 10^3$ /µL.

Before surgery, a prophylactic treatment of amoxicillin was prescribed. A 12-mm camera port was placed in the periumbilical position under an open technique to create

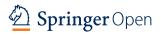

© 2016 The Author(s). **Open Access** This article is distributed under the terms of the Creative Commons Attribution 4.0 International License (http://creativecommons.org/licenses/by/4.0/), which permits unrestricted use, distribution, and reproduction in any medium, provided you give appropriate credit to the original author(s) and the source, provide a link to the Creative Commons license, and indicate if changes were made.

Full list of author information is available at the end of the article

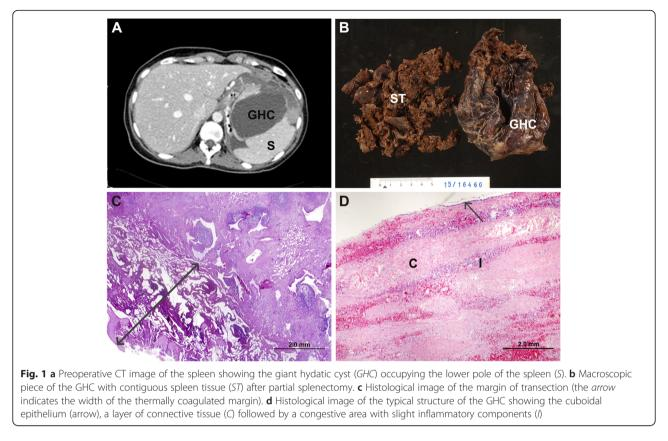

penumoperitoneum. Three (one 10 mm and two 5 mm) working ports were placed to the left and right of the camera port. First, the spleen was fully mobilized by dividing the splenocolic and gastrosplenic ligaments. Short gastric vessels were divided with the Ligasure device (Valleylab, Boulder, CO, USA), and a giant splenic cyst was found. A total of 1800 cm<sup>3</sup> of fluid was aspirated. Dissection and coagulation of the spleen parenchyma was achieved by using a Ligasure device (Valleylab, Boulder, CO, USA) and Coolinside Device Model 5L11 (Apeiron Medical, Valencia, Spain), respectively. The partial splenectomy was performed resecting the vast majority of the cyst leaving a small portion of the capsule in the remnant spleen. The Coolinside device was connected to the Apeipower RF generator and a power level of 9 (equivalent to 200 W) was set (Fig. 2). Four dispersive pads (118 cm<sup>2</sup> each) were placed on the patient's back and thighs. No vascular clamping was necessary. The estimated blood loss was less than 200 mL. No unusual events were observed during the postoperative period. The patient was discharged 3 days after surgery.

The histological analysis showed splenic parenchyma with normal architecture without evidence of a lymphoproliferative process. Figure 1b shows a macroscopic view of the giant hydatic cyst with contiguous spleen tissue. The histological analysis revealed a ~5 mm deep transection margin (thermally coagulated zone) (Fig. 1c). We also observed an area of cystic aspect lined by epithelium with cuboidal cells (see Fig. 1d) and dystrophic calcification areas, which is the typical lining of an epithelial (primary) splenic cyst.

Nine days after discharge, the patient was readmitted due to pain in the left side of the abdomen for 24 h without nausea or vomiting or changes in bowel or urinary habits. The abdominal echography revealed normal changes in the splenic morphology associated with the partial splenectomy and an evident fluid serous collection. Taking the clinical findings into account, the patient was readmitted. Four days after the readmission, a pigtail catheter was used to drain 340 mL of fluid. The culture results were negative, ruling out abscess and hematoma. The patient was discharged a day later (5 days after readmission). Eight months after surgery, the patient was asymptomatic and the platelet count did not show changes (platelet count was  $109 \times 10^3/\mu$ L).

# Discussion

RF energy has been shown to be a safe and effective method of thermal coagulation of tissue, both in splenic preservation surgery after traumatic splenic rupture [3–6] and during surgical splenectomy. The first surgical cases were conducted via laparotomy and used either single RF electrodes or RF devices based on needle-arrays [1, 7–9].

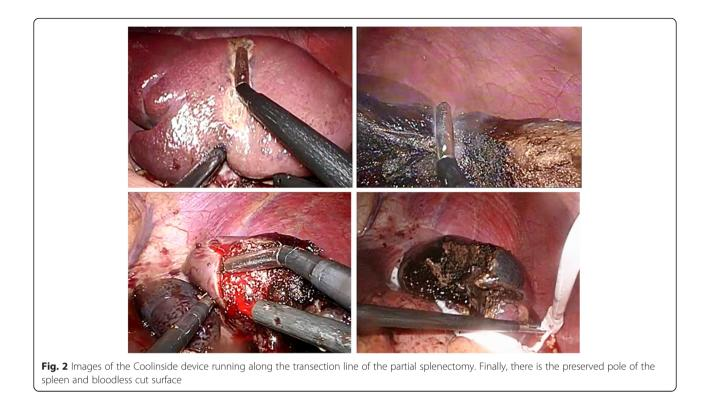

The laparoscopic approach has only been conducted in a few cases [10-12]. Using needle-like devices means that the dissection of the splenic parenchyma has to be conducted with an additional device (e.g., surgical scalpel or an ultrasonic dissector [10]) through the midline of the previously coagulated plane. Prior to this, the electrodes have to be carefully inserted into the tissue and an appropriate protocol for delivering RF power has to be set in order to create a 1-cm thick coagulated parenchyma resection plane. These protocols often involve replacement of the electrodes, and hence several RF application runs (up to 14) which make the procedure longer, with an RF phase up to 50 min long [12]. Unlike the needle-like devices, the saline-linked device (TissueLink Medical Inc, Dover, NH, USA) is a pencil-type electrosurgical device based on an externally irrigated monopolar RF electrode. The surgeon moves it continuously over the tissue surface to be coagulated. There are only three studies reporting the use of this device for partial splenectomy [13–15]. Although some design changes have been implemented in this device to make dissection feasible, transection of the coagulated tissue is usually accomplished with a second device, such as scissors [14] or ultrasonic dissector [13]. This report describes the first case of laparoscopic partial splenectomy using the Coolinside device, which provides both coagulation and transection of the parenchyma and eventually the protective coagulation of the remnant side. The device seems to provide excellent results in minimizing intraoperative and postoperative blood loss without clamping maneuvers. In contrast to previous techniques described [7], this device facilitates the recognition of structures during the transection of the spleen, creating a wide band of coagulated tissue adjacent to the line of transection. In the case of liver resection, the band may reach a distance of up to 1 cm from the resection margin, as found in previous experimental and clinical studies [2, 16, 17]. In the spleen, the coagulated tissue was up to 5 mm thick, which seems to be greater than the depth obtained with other devices [13–15], although this depth may vary with the duration of the contact and power setting. Therefore, some potential limitation should also be addressed: a complete knowledge of the consequences of leading a wide band of coagulation the remnant spleen is not yet available and this greater coagulation may lead to a smaller remnant spleen.

### Conclusions

Laparoscopic partial splenectomy using the Coolinside device appears to be safe and effective in terms of transection and hemostasis, which permits the preservation of the splenic function and may be particularly relevant in the treatment of abdominal trauma of the spleen. However, future randomized and prospective trials will be necessary to determine whether this device is superior to other techniques.

#### Abbreviations

CT, computed tomography; RF, radiofrequency

#### Acknowledgements

This work was partially supported by the Spanish "Programa Estatal de Investigación, Desarrollo e Innovación Orientada a los Retos de la Sociedad" under Grant TEC2014-52383-C3-R (TEC2014-52383-C3-1-R and TEC2014-52383-C3-3-R).

#### Authors' contributions

RQ wrote the final manuscript and analyse the results. IP, FB and LG were responsible for the surgical procedure. MI carried out the pathological analysis of the specimen. EB collaborated in the analysis and draft of the publication. All authors read and approved the final manuscript.

#### **Competing interests**

FB, EB, and RQ declare stock ownership in Apeiron Medical S.L., a company that has a license for the Patent US 8,303,584, on which the device has been employed. The other authors declare that they have no competing interests.

#### Consent for publication

Written informed consent was obtained from the patient for the publication of this report and any accompanying images.

#### Author details

<sup>1</sup>Department of Experimental and Health Sciences, Universitat Pompeu Fabra, Parc de Recerca Biomèdica de Barcelona Doctor Aiguader 88, Barcelona 08003, Spain. <sup>2</sup>Unit of Hepato-Biliary and Pancreatic Surgery, Department of Surgery, Hospital del Mar, Barcelona, Spain. <sup>3</sup>Department of Pathology, Hospital del Mar, Barcelona, Spain. <sup>4</sup>Biomedical Synergy, Electronic Engineering Department, Universitat Politècnica de València, Valencia, Spain.

#### Received: 5 May 2016 Accepted: 23 July 2016 Published online: 24 August 2016

#### References

- 1. Bong JJ, Kumar R, Spalding D. A novel technique of partial splenectomy using radiofrequency ablation. J Gastrointest Surg. 2011;15(2):371–2.
- Burdio F, et al. A new single-instrument technique for parenchyma division and hemostasis in liver resection: a clinical feasibility study. Am J Surg. 2010; 200(6):e75–80.
- Stella M, et al. Conservative management of a spleen trauma using radiofrequency. Ann Ital Chir. 2005;76(6):559–61.
- Jarry J, et al. Video. Radiofrequency fulguration of the spleen under laparoscopy to stop iatrogenic hemorrhage. Surg Endosc. 2012;26(4): 1163–4.
- Li Y, et al. Laparoscopic radiofrequency ablation for traumatic splenic rupture. J Surg Res. 2013;185(2):711–6.
- Wu Y, et al. Application of radiofrequency ablation for splenic preservation. J Surg Res. 2015;193(2):781–7.
- Habib NA, et al. How we do a bloodless partial splenectomy. Am J Surg. 2003;186(2):164–6.
- Karadayi K, Turan M, Sen M. A new technique for partial splenectomy with radiofrequency technology. Surg Laparosc Endosc Percutan Tech. 2011; 21(5):358–61.
- Liese J, et al. Partial spleen resection with a radiofrequency needle device—a pilot study. Langenbecks Arch Surg. 2013;398(3):449–54.
- De Greef E, et al. Partial laparoscopic splenectomy for splenic abscess because of Salmonella infection: a case report. J Pediatr Surg. 2008;43(5): E35–8.
- 11. Gumbs AA, et al. Laparoscopic partial splenectomy using radiofrequency ablation. J Laparoendosc Adv Surg Tech A. 2008;18(4):611–3.
- Khelif K, et al. Laparoscopic partial splenectomy using radiofrequency ablation for nonparasitic splenic cysts in two children. J Laparoendosc Adv Surg Tech A. 2006;16(4):414–7.
- 13. Itamoto T, et al. Radiofrequency-assisted partial splenectomy with a new and simple device. Am J Surg. 2006;192(2):252–4.
- 14. Velanovich V, Weaver M. Partial splenectomy using a coupled salineradiofrequency hemostatic device. Am J Surg. 2003;185(1):66–8.
- Dudi-Venkata NN, et al. Laparoscopic partial splenectomy performed by monopolar saline-cooled radiofrequency coagulation. J Laparoendosc Adv Surg Tech A. 2014;24(7):502–5.

Oncol. 2008;34(5):599–605.
17. Navarro A, et al. Laparoscopic blood-saving liver resection using a new radiofrequency-assisted device: preliminary report of an in vivo study with pig liver. Surg Endosc. 2008;22(5):1384–91.

# Submit your manuscript to a SpringerOpen<sup>®</sup> journal and benefit from:

- Convenient online submission
- Rigorous peer review
- Immediate publication on acceptance
- Open access: articles freely available online
- ► High visibility within the field
- Retaining the copyright to your article

#### Submit your next manuscript at > springeropen.com