Document downloaded from:

http://hdl.handle.net/10251/61177

This paper must be cited as:

García Herraiz, A.; Leiva García, R.; Cañigral-Ortíz, A.; Silvestre, FJ.; Garcia-Anton, J. (2012). Confocal laser scanning microscopy for the study of the morphological changes of the postextraction sites. Microscopy Research and Technique. 75(4):513-519. doi:10.1002/jemt.21085.



The final publication is available at http://dx.doi.org/10.1002/jemt.21085

Copyright Wiley

Additional Information

# CONFOCAL LASER SCANNING MICROSCOPY (CLSM) FOR THE STUDY OF THE MORPHOLOGICAL CHANGES OF THE POST-EXTRACTION SITES

Brief title: CLSM and post-extraction changes

**Authors:** Ariadna García-Herraiz <sup>a</sup>, Rafael Leiva-García <sup>b</sup>, Aránzazu Cañigral-Ortiz <sup>a</sup>, Francisco Javier Silvestre <sup>a</sup>, José García-Antón <sup>b</sup>.

## **Primary institutions:**

<sup>a</sup> Unidad de Pacientes Especiales. Departamento de Estomatología. Universidad de Valencia.
<sup>b</sup> Ingeniería Electroquímica y Corrosión (IEC). Departamento de Ingeniería Química y Nuclear. Universidad Politécnica de Valencia.

## Addresses:

<sup>a</sup> Unidad de Pacientes Especiales. Departamento de Estomatología. Universidad de Valencia. Address: Gascó Oliag 1. 46010 Valencia. Spain.

<sup>b</sup> Ingeniería Electroquímica y Corrosión (IEC). Departamento de Ingeniería Química y Nuclear. Universidad Politécnica de Valencia. Address: Camino de Vera s/n. 46022 Valencia. Spain.

**Corresponding address:** José García-Antón. Address: Ingeniería Electroquímica y Corrosión (IEC). Departamento de Ingeniería Química y Nuclear. Universidad Politécnica de Valencia. Camino de Vera s/n. 46022 Valencia. Spain. Telephone: +34 963877632; fax: +34 3877639. E-mail address: jgarciaa@iqn.upv.es

Key words: CLSM, Tooth extraction, Socket healing, Alveolar changes.

## ABSTRACT

A better understanding of the remodeling process of post-extraction sockets is essential in dental treatment planning. The aim of this study was to evaluate whether Confocal Laser Scanning Microscopy (CLSM) can be applied to imaging contour changes of post-extraction sites, as well as to its quantification with image analysis of obtained three-dimensional images. This work describes a new application of the CLSM technique. The system used was the OLS3100-USS, LEXT model (Olympus®). CLSM was used for the surface analysis of the extraction site. The measurements taken with CLSM were: 1) mesio-distal distance, 2) alveolar ridge thickness, and 3) vestibular and lingual alveolar ridge height. Results of study casts scanning at baseline, one and three months after tooth extraction, with CLSM are well-detailed images of post-extraction areas. The CLSM technique used in study casts is a valid method to measure the dimensional changes that happen in the edentulous area after tooth extraction. This technique allows the evaluation of changes in mesio-distal distance, thickness of the alveolar ridge and alveolar ridge height based on the measurements on the alveolar contours.

#### INTRODUCTION

Tooth extraction is one of the most common treatments in dentistry. The alveolar process is a tooth-dependant tissue that develops in conjunction with the eruption of the teeth. The volume as well as the shape of the alveolar process is determined by the shape of the teeth, their axis of eruption and eventual inclination. Therefore, when the tooth is extracted, the alveolar process undergoes atrophy, due to the loss of its function (Van der Weijden et al., 2009). Resorption of the alveolar process after tooth extraction may compromise the functionality and aesthetics of dental implants and prosthetic restorations. Consequently, a better understanding of the remodeling process of post-extraction sockets is essential in dental treatment planning, since this process generates changes in the clinical layout of the socket.

Morphological changes in extraction sockets have been described by cephalometric measurements (Atwood, 1963), study cast measurements (Pietrokovsky and Massler, 1967), radiographic analysis (Schropp et al., 2003), clinical contour changes (Lam, 1960) and direct measurements of the ridge following surgical re-entry procedures (Araújo and Lindhe, 2009, 2005; Botticelli et al., 2004; Fickl et al., 2008).

One of the main problems in the study of alveolar changes after tooth extraction is ionizing radiation generated by the radiographic analysis. Conventional radiographies do not permit three-dimensional studies. Computer Tomography (CT) generates three-dimensional images of the alveolar bone and is used for planning the implant surgery. However CT produce ionizing radiation that are harmful to the patient; consequently, CT is not recommended for the study of morphological changes after tooth extraction, because it would expose patients to unnecessary radiation dose.

Instead, the Confocal Laser Scanning Microscopy (CLSM) technique can be used to study contour changes of the edentulous area in study casts. This technique allows the visualization of the soft tissues of post-extraction sockets, which can not be collected by CT. Moreover, CLSM is a non-invasive and non-damaging technique and absolutely harmless for the patient.

CLSM is an optical microscope that includes a laser light as light source and an electronic system which helps on image collecting. A schematic diagram of the optical pathway in a CLSM system is illustrated in Figure 1. After passing through a first pinhole, the laser light is projected into the specimen by the dichroic mirror. The light emitted from the sample is collected by the objective lens and passes through pinhole 2. This pinhole discards rays that are reflected by out-of-focus planes. The main advantages of CLSM are: 1) removal of the veil that produces regions outside the in-focus plane, obtaining a greater contrast, 2) a greater

resolution due to the use of a laser light as the light source, 3) the system can take images at different depths by varying the in-focus plane, 4) the images can be represented using tridimensional reconstruction and 5) it is possible to digitalize the image and use imaging techniques as morphometric measures (Martínez et al., 2008).

CLSM has been used in dentistry for the characterisation of the composite-dentin interface in dental restorations (Bitter et al., 2009; Ding et al., 2010; Pioch et al., 2004), for the study of the performance of the materials used in dental restorations (Belli et al., 2009; Etman et al., 2009) and in the assessment of the cariostatic effect of restorative materials or fluoride compounds (Büyükyilmaz et al., 1997; Czochrowska et al.,1998; De Carvalho et al., 2009; González-Cabezas et al., 1998; Ogaard et al., 1996; Okuda et al., 2003; Umino et al., 2005). CLSM has also been used in the examination of the alveolar bone (Baschong et al., 2001; Favia et al., 2009; Iyama et al., 1997; Nishikawa et al., 2006; Pilolli et al., 2008; Suzuki et al., 1997; Traini et al., 2007) and the dental hard tissues (Crincoli et al., 2007; Girija et al., 2003; Goracci et al., 1999; Grötz et al., 1998; Kabasawa et al., 1995; Kagayama et al., 1997; Love and Chandler 1996; Lucchese et al., 2008; Radlanski et al., 2001; Saini et al., 2007; Sakakura et al., 1998; Scivetti et al., 2007; Sønju et al., 1997), in microbiological evaluation (Dige et al., 2007; Takenaka et al., 2001; Zaura-Arite et al., 2001) and in the study of the peridental soft tissues (Chantawiboonchai et al., 1998). Nevertheless, this technique has never been used in the study of the clinical contour changes following tooth extraction.

The aim of this study was to evaluate whether CLSM can be applied to imaging contour changes of post-extraction sites, as well as to its quantification through image analysis of obtained three-dimensional images. This article describes a new application of the CLSM technique.

## MATERIALS AND METHODS

This study was approved by the ethical committee of Doctor Peset University Hospital of Valencia, Spain (Approval Protocol number 30/11).

#### **Specimens**

Patients who visited Doctor Peset University Hospital Dentistry Service for a tooth extraction were randomly selected. All selected patients signed informed consent. Patients with systemic diseases preventing dental outpatient treatment, medications that alter bone metabolism and pregnant women were excluded.

After tooth extraction, a silicone print of the post-extraction site was taken (fluid silicone Aquasil Ultra LV on putty silicone Aquasil Soft Putty, Dentsply®). After that, the silicone print was emptied with plaster (Vel-Mix Stone, ISO type IV, Kerr®) to obtain the study cast. When the plaster set down, the study of the post-extraction site was carried out by the CLSM technique. New silicone prints were taken to assess contour changes in the extraction area at one and three months after tooth extraction.

Finally, the sample was composed of 24 post-extraction sites at baseline and one month after tooth extraction. 16 specimens of post-extraction sites three months after tooth extraction were taken.

### **Confocal Laser Scanning Microscopy**

The system used was the OLS3100-USS, LEXT model (Olympus®). This microscope allows the observation and the analysis of surfaces and microstructures of materials with a maximum resolution of 120 nm in X / Y and 10 nm in Z. The light sources of the LEXT system are a laser diode with a wavelength of 408 nm for confocal microscopy (CLSM) and non-confocal microscopy (LSM) and a 100W halogen lamp for conventional microscopy (bright or dark field, polarization and differential interference contrast (DIC) microscopy). It has a motorized stage that permits moving quickly to the interesting region.

Specimens were observed using a 2.5x lens, with a magnification of 25 increases. The observations were taken using a 4x6 grid (4 horizontal sections and 6 vertical sections). The sections were recorded at a size of 4.8x6.4 mm and a lateral resolution of 6.25x6.25 µm. Each section had a maximum depth of 10 mm.

Three-dimensional imaging allows the acquisition of transverse and longitudinal contours of the post-extraction site. All the measurements were taken at five points of the post-extraction site. Figure 2a shows the 5 longitudinal sections placed in: 1) the most vestibular part, 2) the fourth part of the length, in the vestibular part, 3) the central part, 4) the fourth part of the length, in the lingual part, 5) the most lingual part. Figure 2b shows the 5 transversal sections placed in: 1) the most mesial part, 2) the fourth part of the length, in the most mesial part, 2) the fourth part of the length, in the distal part, 5) the most lingual part. Figure 2b shows the 5 transversal sections placed in: 1) the most mesial part, 2) the fourth part of the length, in the distal part, 5) the most distal part.

#### Measurements taken with the CLSM

1. *Mesio-distal distance:* it measures the mesio-distal distance between the teeth adjacent to the post-extraction site at baseline, one month and three months after extraction to assess possible movements of the teeth towards the edentulous space. The distances were obtained from the base of the tooth, near the top of the gingiva. Figure 3a shows the mesio-distal distance of the section number 2 of the Figure 2a.

2. *Alveolar ridge thickness:* it measures the vestibular-lingual width of the alveolar ridge in the post-extraction site at baseline, one month and three months after tooth extraction. The measurements were taken in the site where the gingiva was beginning to have a negative slope. Figure 3b show the mesio-distal distance of the section number 2 of the Figure 2b.

3. *Vestibular and lingual alveolar ridge height:* it measures the distance that the lingual and vestibular alveolar ridges are placed in relation to the highest point of the gingiva in the mesial part of the extraction site. As the reference point of the gingiva could change at one and three months after the tooth extraction, the following measures were used:

 $H_0$ : it measures the distance from the top of the mesial tooth of the extraction site to the highest point of the gingiva in the mesial part of the edentulous space at baseline.

H<sub>1</sub>: it measures the distance from the top of the mesial tooth of the extraction site to the highest point of the gingiva in the mesial part of the edentulous space at one month.

 $H_3$ : it measures the distance from the top of the mesial tooth of the extraction site to the highest point of the gingiva in the mesial part of the edentulous space at three months.

The height at which the ridge was at baseline was determined by measuring the distance between the reference point of the gingiva used in  $H_0$  and the highest point of the lingual or vestibular alveolar crest in the different outlines, like it is shown at Figure 4.

To determine the height at one and three months, the distance between the reference point of the gingiva used in  $H_1$  and  $H_3$  and the highest point of the lingual or vestibular alveolar ridge was measured in the different outlines. Figure 5 shows the schematic illustration of the outlines at baseline and one month following tooth extraction.

#### **Statistical Analysis**

Statistical Analysis was performed using SPSS software (SPSS for Windows 17.0; SPSS Inc., Chicago, IL, USA). Nonparametric tests were used because the distribution of the sample was not known and the sample had less than 30 post-extraction sites. The

measurements taken at baseline, one and three months after tooth extraction were compared using Friedman test. The one and three-months changes were performed using Wilcoxon test. The level of significance was set at 5% for all the tests.

## RESULTS

#### Visualization of the post-extraction sites

Results of study casts scanning at baseline, one and three months after tooth extraction, with CLSM are well-detailed images of post-extraction areas. Figure 6 shows post-extraction areas after they were scanned with CLSM.

#### Measurement of post-extraction changes

The post-extraction changes one and three months after tooth extraction are shown in Table 1. Changes in vestibular and lingual ridge height are not provided in percentage because the measurements were obtained from the height of the tooth and not from the original height of the alveolar ridge.

The mesio-distal distance taken at baseline was higher than at one and three months after tooth extraction in the five measurement points. Significant differences were observed between the measurements taken at points 2, 3 and 4 at baseline, one and three months after tooth extraction (p<0.05; Friedman).

The alveolar ridge thickness at baseline was higher than one and three months after tooth extractions in the five measurement points. The smaller resorption occurred at the ends of the edentulous area, next to the adjacent teeth. Significant differences were observed in all measurement points at baseline, one and three months after tooth extraction (p<0.05; Friedman).

As regards the vestibular and lingual alveolar ridge height, point 1 was used to measure the distance from the top of the mesial tooth of the extraction site to the highest point of the gingiva in the mesial part of the edentulous area at baseline (H<sub>0</sub>), one month (H<sub>1</sub>) and three months after tooth extraction (H<sub>3</sub>). Thus, one and three-months changes shown in Table 1 are similar in the vestibular and lingual parts. H<sub>0</sub> was significantly lower than H<sub>1</sub> and H<sub>3</sub> (p<0.05; Friedman). Therefore, there was a loss of height in the gingiva of the mesial tooth at the extraction site. In the rest of the points measured on the lingual ridge, height loss was greater three months after tooth extraction and the differences were statistically significant at all points (p<0.05; Friedman). By contrast, in the vestibular ridge height loss was greater three months after tooth extraction, but only points 1, 2 and 5 were statistically significant (p<0.05; Friedman).

Finally, when comparing the height of the lingual and vestibular ridge, the vestibular ridge was placed apical to the lingual ridge at all measurement points and times. The vestibular ridge was located significantly apical (p<0.05; Wilcoxon), except for point 4 at baseline.

#### DISCUSSION

The use of addition silicone in study casts for further analysis by the CLSM is an accurate and stable technique, as is reported in many studies (Aguilar et al., 2010; Chen et al., 2004; Faria et al., 2008; Pereira et al., 2010; Thongthammachat et al., 2002). In addition, the significant differences obtained when comparing measures at baseline, one and three months after tooth extraction suggest that the variations are due to changes in the socket after tooth extraction and not to variations in the silicone morphology.

Moreover, when a tooth is lost, the structural integrity of the dental arch is interrupted, with the subsequent a re-alignment of the teeth to reach a new balance state. Frequently the teeth adjacent to the edentulous area move towards it. Specially the teeth placed in the distal part of the post-extraction site can move as a whole, although the inclination movement is more common (Shillingburg, 2002). The decrease in mesio-distal distance found, suggests the re-alignment of teeth discussed above. In addition, the significant differences in mesio-distal distances obtained at points 2, 3 and 4 indicate an inclination movement of the tooth distal to the edentulous area.

This movement should be taken into account when an extracted tooth is going to be replaced by any prosthetic restoration, because if the edentulous space is greatly reduced, its placement will be difficult.

Regarding the alveolar ridge thickness, CLSM permits the assessment of the horizontal resorption that generates a narrower alveolar ridge. Schropp et al. (2003) estimated bone healing and soft-tissue contour changes following single-tooth extraction. They assessed the resorption at three, six and twelve months following the removal of the tooth. Schropp et al. (2003) stated that approximately two thirds of the reduction of the width of the alveolar ridge

occurred within the first three months after tooth extraction. Their results would agree with the value of 38.6% thickness reduction found at three months after tooth extraction in the central part of the post-extraction site. Pietrokovsky and Massler (1967) measured the alveolar resorption in plaster models by overlying the contralateral quadrant of the edentulous area. The mean value of resorption in the central part was 5.39 mm. These results are similar than those obtained in this study at the central point three months after tooth extraction: 5 mm. But Pietrokovsky and Massler did not indicate the time between tooth extraction and the study measurements.

The alveolar ridge thickness will determine the possibility of placing a dental implant as well as the aesthetic of dental restorations. If the alveolar ridge is narrow after tooth extraction it will be necessary the use of techniques to increase the alveolar ridge thickness to replace the missing tooth.

About the alveolar ridge height, the difference between  $H_0 - H_1$  and  $H_0 - H_3$  can be measured by CLSM and suggests that there is a gingival retraction in the tooth mesial to the post-extraction site. This retraction may cause aesthetic and clinical alteration like disturbing feelings. The changes obtained in lingual ridge height by the CLSM technique indicate that the lingual alveolar ridge experiences a vertical decrease after tooth extraction. By contrast, the vestibular ridge shows less resorption after three months than after one month. This could be due to the way of healing of the post-extraction site and the measuring procedure. The heights of the alveolar ridges were taken from a fixed reference point to the highest point of the alveolar ridge. After tooth extraction, the socket is reepithelialized and filled with new bone, and the old bone is remodelled. Since the lingual ridge is coronal than vestibular, the plane of the socket is inclined. Therefore, the horizontal resorption of the vestibular ridge could cause the highest point of the vestibular ridge to be more coronal and lingual than before extraction.

The study of the clinical profiles after tooth extraction will improve the design of clinical protocols after tooth extraction. The clinical profiles of the socket are very important in the aesthetics of dental restorations that will be placed in the position of the missing tooth.

In conclusion, the use of CLSM for cast analysis is a valid method to measure the dimensional changes that occur in the edentulous area after tooth extraction. This technique allows the evaluation of changes in mesio-distal distance and alveolar ridge thickness and height by taking measurements on the alveolar contours.

## ACKNOWLEDGMENTS

We wish to express our gratitude to MEC (AP2008-01653), to FEDER, to the Generalitat Valenciana for its help in the CLSM acquisition (MY08/ISIRM/S/100), and to Dr. Asunción Jaime for her translation assistance.

#### REFERENCES

Aguilar ML, Elias A, Vizcarrondo CE, Psoter WJ. 2010. Analysis of three-dimensional distortion of two impression materials in the transfer of dental implants. J Prosthet Dent 103: 202-209.

Araújo MG, Lindhe J. 2009. Ridge alterations following tooth extraction with and without flap elevation: an experimental study in the dog. Clin Oral Implants Res 20: 545-549.

Araújo MG, Lindhe J. 2005. Dimensional ridge alterations following tooth extraction. An experimental study in the dog. J Clin Periodontol 32: 212-218.

Atwood DA. 1963. Postextraction changes in the adult mandible as illustrated by microradiographs of midsagital sections and serial cephalometric roentgenograms. J Pros Den 13: 810-824.

Baschong W, Suetterlin R., Hefti A, Schiel H. 2001. Confocal laser scanning microscopy and scanning electron microscopy of tissue Ti-implant interfaces. Micron 32: 33-41.

Belli R, Pelka M, Petschelt A, Lohbauer U. 2009. In vitro wear gap formation of self-adhesive resin cements: a CLSM evaluation. J Dent 37: 984-993.

Bitter K, Paris S, Mueller J, Neumann K, Kielbassa AM. 2009. Correlation of scanning electron and confocal laser scanning microscopic analyses for visualization of dentin/adhesive interfaces in the root canal. J Adhes Dent 11: 7-14.

Botticelli D, Berglundh T, Lindhe J. 2004. Hard-tissue alterations following immediate implant placement in extraction sites. J Clin Periodontol 31: 820-828.

Büyükyilmaz T, Ogaard B, Duschner H, Ruben J, Arends J. 1997. The caries-preventive effect of titanium tetrafluoride on root surfaces in situ as evaluated by microradiography and confocal laser scanning microscopy. Adv Dent Res 11: 448-452.

Chantawiboonchai P, Warita H, Ohya K, Soma K. 1998. Confocal laser scanning-microscopic observations on the three-dimensional distribution of oxytalan fibres in mouse periodontal ligament. Arch Oral Biol 43: 811-817.

Chen SY, Liang WM, Chen FN. 2004. Factors affecting the accuracy of elastometric impression materials. J Dent 32: 603-609.

Crincoli V, Scivetti M, Di Bisceglie MB, Lucchese A, Favia G. 2007. Odontoma: retrospective study and confocal laser scanning microscope analysis of 52 cases. Minerva Stomatol 56: 611-620.

Czochrowska E, Ogaard B, Duschner H, Ruben J, Arends J. 1998. Cariostatic effect of a light-cured, resin-reinforced glass-ionomer for bonding orthodontic brackets in vivo. A

combined study using microradiography and confocal laser scanning microscopy. J Orofac Orthop 59: 265-273.

De Carvalho FG, Puppin-Rontani RM, Soares LE, Santo AM, Martin AA, Nociti-Junior FH 2009. Mineral distribution and CLSM analysis of secondary caries inhibition by fluoride/MDPB-containing adhesive system after cariogenic challenges. J Dent 37: 307-314.

Dige I, Nilsson H, Kilian M, Nyvad B. 2007. In Situ Identification of streptococci and other bacteria in initial dental biofilm by confocal laser scanning microscopy and fluorescence in situ hybridization. Eur J Oral Sci 115: 459-467.

Ding PG, Matzer AR, Wolff D, Mente J, Pioch T, Staehle HJ, Dannewitz B. 2010. Relationship between microtensile bond strength and submicron hiatus at the compositedentin interface using CLSM visualization technique. Dent Mater 26: 257-263.

Etman MK. 2009. Confocal examination of subsurface cracking in ceramic materials. J Prosthodont 18: 550-559.

Favia G, Pilolli GP, Maiorano E. 2009. Histologic and histomorphometric features of bisphosphonate-related osteonecrosis of the jaws: an analysis of 31 cases with confocal laser scanning microscopy. Bone 45: 406-413.

Faria AC, Rodrigues RC, Macedo AP, Mattos Mda G, Ribeiro RF. 2008. Accuracy of stone casts obtained by different impression materials. Braz Oral Res 22: 293-298.

Fickl S, Zuhr O, Wachtel H, Bolz W, Huerzeler M. 2008. Tissue alterations alter tooth extraction with and without surgical trauma: a volumetric study in the beagle dog. J Clin Periodontol 35: 356-363.

Girija V, Stephen HC. 2003. Characterization of lipid in mature enamel using confocal laser scanning microscopy. J Dent 31: 303-311.

González-Cabezas C, Fontana M, Dunipace AJ, Li Y, Fischer GM., Proskin HM, Stookey GK 1998. Measurement of enamel remineralization using microradiography and confocal microscopy. A correlational study. Caries Res 32: 385-392.

Goracci G, Mori G, Baldi M. 1999. Terminal end of the human odontoblast process: a study using SEM and confocal microscopy. Clin Oral Investig 3: 126-132.

Grötz KA, Duschner H, Reichert TE, De Aguiar EG, Götz H, Wagner W. 1998. Histotomography of the odontoblast processes at the dentine-enamel junction of permanent healthy human teeth in the confocal laser scanning microscope. Clin Oral Investig 2: 21-25.

Iyama S, Takeshita F, Ayukawa Y, Kido MA, Suetsugu T, Tanaka T. 1997. A study of the regional distribution of bone formed around hydroxyapatite implants in the tibiae of

streptozotocin-induced diabetic rats using multiple fluorescent labeling and confocal laser scanning microscopy. J Periodontol 68: 1169-1175.

Kabasawa M, Ejiri S, Hanada K, Ozawa H. 1995. Histological observations of dental tissues using the confocal laser scanning microscope. Biotech Histochem 70: 66-69.

Kagayama M, Sasano Y, Mizoguchi I, Takahashi I. 1997. Confocal microscopy of cementocytes and their lacunae and canaliculi in rat molars. Anat Embryol (Berl) 195: 491-496.

Lam RV. 1960. Contour changes of the alveolar processes following extractions. J Pros Den 10: 25-32.

Love RM., Chandler NP. 1996. A scanning electron and confocal laser microscope investigation of tetracycline-affected human dentine. Int Endod J 29: 376-381.

Lucchese A, Pilolli GP, Petruzzi M, Crincoli V, Scivetti M, Favia G. 2008. Analysis of collagen distribution in human crown dentin by confocal laser scanning microscopy. Ultrastruct Pathol 32: 107-111.

Martínez A. 2008. Microscopía Láser Confocal. In: Microscopía y Análisis de Imagen en Biología. Martínez JL, editor. Universidad de Oviedo, Oviedo.

Nishikawa T, Masuno K, Mori M, Tajime Y, Kakudo K, Tanaka A. 2006. Calcification at the interface between titanium implants and bone: observation with confocal laser scanning microscopy. J Oral Implantol 32: 211-217.

Ogaard B, Duschner H, Ruben J, Arends J. 1996. Microradiography and confocal laser scanning microscopy applied to enamel lesions formed in vivo with and without fluoride varnish treatment. Eur J Oral Sci 104: 378-383.

Okuda M, Pereira PN, Nikaido T, Tagami J. 2003. Evaluation of in vitro secondary caries using confocal laser scanning microscope and X-ray analytical microscope. Am J Dent 16: 191-196.

Pereira JR, Murata KY, Valle AL, Ghizoni JS, Shiratori FK. 2010. Linear dimensional changes in plaster die models using different elastomeric materials. Braz Oral Res 24: 336-41. Pietrokovski J, Massler M. 1967. Alveolar ridge resorption following tooth extraction. J Prosthet Dent 17: 21-27.

Pilolli GP, Lucchese A, Maiorano E, Favia G. 2008. New approach for static bone histomorphometry: confocal laser scanning microscopy of maxillo-facial normal bone. Ultrastruct Pathol 32: 189-192.

Pioch T, Sorg T, Stadler R, Hagge M, Dörfer CE. 2004. Resin penetration through submicrometer hiatus structures: a SEM and CLSM study. J Biomed Mater Res B Appl Biomater 15: 238-243.

Radlanski RJ, Renz H, Willersinn U, Cordis CA, Duschner H. 2001. Outline and arrangement of enamel rods in human deciduous and permanent enamel. 3D-reconstructions obtained from CLSM and SEM images based on serial ground sections. Eur J Oral Sci 109: 409-414.

Sakakura Y, Yajima T, Tsuruga E. 1998. Confocal laser scanning microscopic study of tartrate-resistant acid phosphatase-positive cells in the dental follicle during early morphogenesis of mouse embryonic molar teeth. Arch Oral Biol 43: 353-360.

Saini R, Azmi AS, Ghani NB, Al-Salihi KA. 2007. Microscopic features of enamel and dentinal caries under confocal laser scanning microscopy (CLSM) and image analyzer: preliminary experimental study. Med J Malaysia 62: 238-240.

Schropp L, Wenzel A, Kostopoulos L, Karring T. 2003. Bone healing and soft tissue contour changes following single-tooth extraction: a clinical and radiographic 12-month prospective study. Int J Periodontics Restorative Dent 23: 313-323.

Scivetti M, Pilolli GP, Corsalini M, Lucchese A, Favia G. 2007. Confocal laser scanning microscopy of human cementocytes: analysis of three-dimensional image reconstruction. Ann Anat 189: 169-174.

Shillingburg HT, Hobo S, Whitsett LD, Jacobi R, Brackett SE. 2002. Fundamentos esenciales en prótesis fija. Barcelona: Quintessence.

Sønju AB, Ogaard B, Duschner H, Ruben J, Arends J, Sönju T. 1997. Caries development in fluoridated and non-fluoridated deciduous and permanent enamel in situ examined by microradiography and confocal laser scanning microscopy. Adv Dent Res 11: 442-447.

Suzuki K, Aoki K, Ohya K. 1997. Effects of surface roughness of titanium implants on bone remodelling activity of femur in rabbits. Bone 21: 507-514.

Takenaka S, Iwaku M, Hoshino E. 2001. Artificial Pseudomonas aeruginosa biofilms and confocal laser scanning microscopic analysis. J Infect Chemother 7: 87-93.

Thongthammachat S, Moore BK, Barco MT 2nd, Hovijitra S, Brown DT, Andres CJ. 2002. Dimensional accuracy of dental casts: influence of tray material, impression material, and time. J Prosthodont 11: 98-108.

Traini T, Degidi M, Iezzi G, Artese L, Piattelli A. 2007. Comparative evaluation of the periimplant bone tissue mineral density around unloaded titanium dental implants. J Dent 35: 84-92. Umino A, Nikaido T, Tsuchiya S, Foxton RM, Tagami J. 2005. Confocal laser scanning microscopic observations of secondary caries inhibition around different types of luting cements. Am J Dent 18: 245-250.

Van der Weijden F, Dell'acqua F, Slot DE. 2009. Alveolar bone dimensional changes of postextraction sockets in humans: a systematic review. J Clin Periodontol 36: 1048-1058.

Zaura-Arite E, Van Marle J, Ten JM. 2001. Confocal microscopy study of undisturbed and chlorhexidine-treated dental biofilm. J Dent Res 80: 1436-1440.

	Point of measurement	One-month changes				Three-months changes			
		μm		%		μm		%	
		Mean	SD	Mean	SD	Mean	SD	Mean	SD
	1	-359	921	-1.9	6.7	-597	1270	-4.1	8.6
Mesio-	2	-490	724	-3.9	6.4	-586	845	-5.5	7.6
distal	3	-354	458	-3.8	4.9	-613	698	-6.4	8.1
distance	4	-98	760	-0.9	7.6	-470	831	-4,6	8.7
	5	-104	954	-1.1	7.0	-727	1250	-5.9	8.9
	1	-1668	2015	-15.2	19.2	-2266	1854	-21.0	15.9
Alveolar	2	-3546	1634	-29.5	11.2	-5047	2188	-41.5	13.4
ridge	3	-3517	2336	-26.4	15.2	-5071	2418	-38.6	14.8
thickness	4	-3269	2086	-25,2	13.9	-4897	1713	-37.8	10.3
	5	-2352	2184	-18.7	17.6	-3366	1932	-26.5	17.2
	1	967	474			1333	395		
Vestibular	2	566	1735			452	1626		
ridge	3	786	1747			465	1360		
height	4	866	1671			672	1099		
	5	800	1595			759	1125		
	1	967	474			1333	395		
Lingual	2	916	853			1084	624		
ridge	3	897	742			823	638		
height	4	835	742			935	709		
	5	876	858			915	640		

 Table 1: Changes obtained at the five measurements points one and three months after tooth extraction.

The results are provided in microns ( $\mu$ m) and in the percentage change from baseline (%). SD: Standard deviation

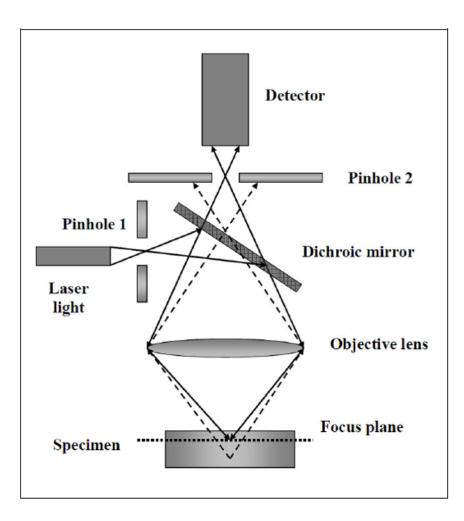

Figure 1: Schematic diagram of the optical pathway in a CLSM system (Martínez et al., 2008)

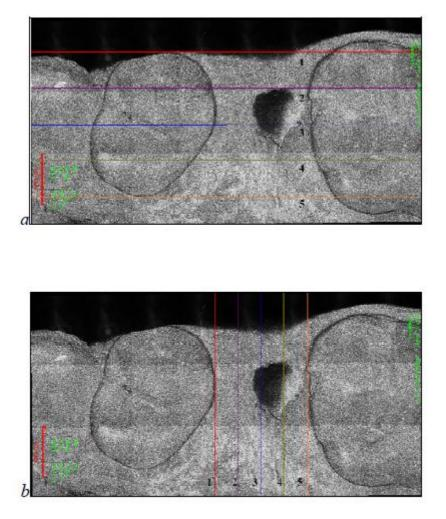

Figure 2: a) 5 longitudinal sections of the post-extraction area; b) 5 transversal sections of the post-extraction area.

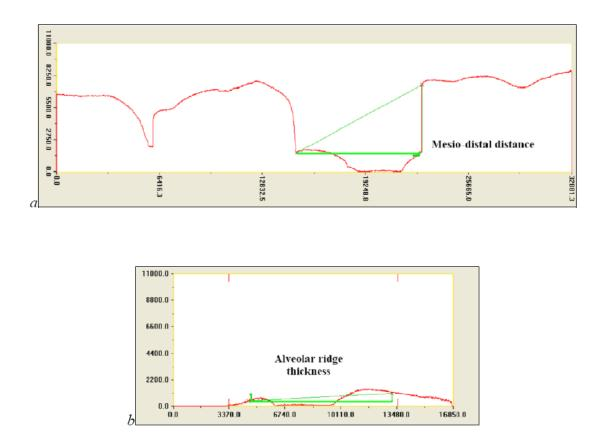

Figure 3: a) Outline of the section number 2 of the Figure 2a, where it is possible to obtain the mesio-distal distance; b) Outline of the section number 2 of the Figure 2b, where it is possible to obtain the alveolar ridge thickness.

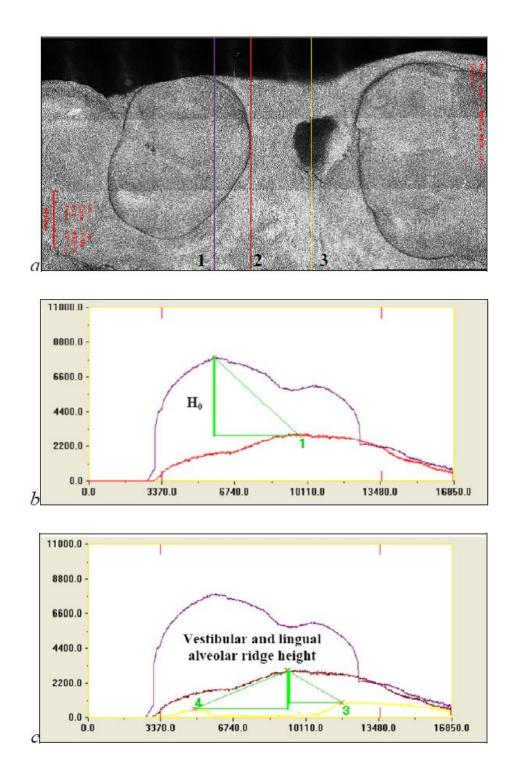

Figure 4: a) CLSM image with the transversal sections of the post-extraction area: 1- passing through the top of the mesial tooth of the extraction site, 2- passing through the highest point of the gingiva in the mesial part of the edentulous space and 3- transversal section of the edentulous space; b and c) Outlines of theses sections, where it is possible to obtain the  $H_0$  and the vestibular and lingual alveolar ridge height.

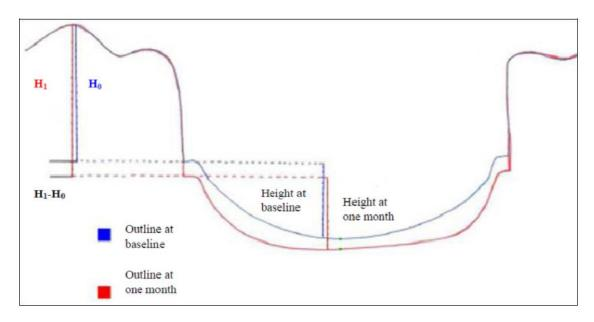

Figure 5: Schematic illustration of  $H_0$  and  $H_1$  measurements in the baseline and one month outlines of the post-extraction site.

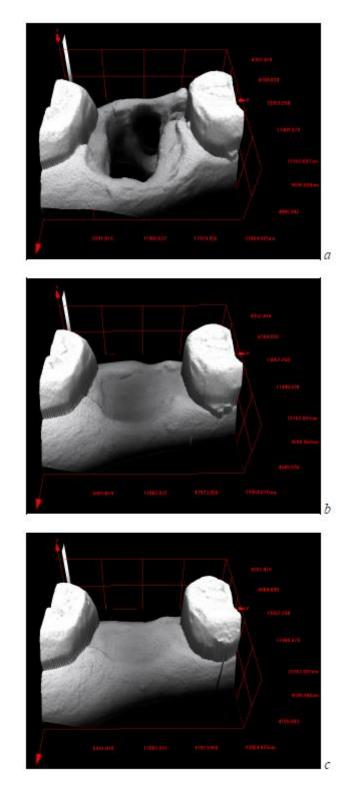

Figure 6: Three-dimensional CLSM images of the post-extraction site at baseline (a), one (b) and three months (c) after tooth extraction.